

CORRECTION



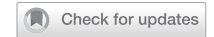

Correction: Advancing brain MRI as a prognostic indicator in hypoxic-ischemic encephalopathy

Yvonne W. Wu, Jessica L. Wisnowski, Hannah C. Glass, Amit M. Mathur, Yi Li, Sarah E. Monsell, Sandra E. Juul and Robert C. McKinstry

© The Author(s), under exclusive licence to the International Pediatric Research Foundation, Inc 2023

Pediatric Research (2024) 95:1381; <https://doi.org/10.1038/s41390-023-02967-7>

Correction to: *Pediatric Research* <https://doi.org/10.1038/s41390-023-02786-w>, published online 11 September 2023

The following two references were missing in the original article:

1. Cizmeci, M.N., Martinez-Biarge, M. & Cowan, F.M. The predictive role of brain magnetic resonance imaging in neonates with hypoxic-ischemic encephalopathy. *Pediatr. Res.* (2023). <https://doi.org/10.1038/s41390-023-02732-w>

Wu, Y.W., Monsell, S.E., Glass, H.C. et al. How well does neonatal neuroimaging correlate with neurodevelopmental outcomes in

infants with hypoxic-ischemic encephalopathy?. *Pediatr. Res.* **94**, 1018–1025 (2023). <https://doi.org/10.1038/s41390-023-02510-8>

They have both been cited in the first sentence of the article as follows:

“We appreciate the comprehensive comments provided by Mehmet et al. [1] regarding our study of brain MRI as a predictor of outcome in infants with hypoxic-ischemic encephalopathy (HIE) [2]”.

The other references were re-numbered accordingly. The original article has been corrected.